

Case Report

# Idiopathic Ileocolonic Intussusception in the Elderly: Case Report and Literature Review

Nonso Mbah\*

Department of Surgery, Chukwuemeka Odumegwu Ojukwu University Teaching Hospital (COOUTH), PMB 5022, Awka, Anambra State, Nigeria.

**\*Corresponding Author: Nonso Mbah**

Department of Surgery, Chukwuemeka Odumegwu Ojukwu University Teaching Hospital (COOUTH), PMB 5022, Awka, Anambra State, Nigeria.  
Email: nonsodr@yahoo.co.uk

**Article Information**

Received: Mar 21, 2024

Accepted: April 08, 2024

Published: April 15, 2024

Archived: www.jclinmedsurgery.com

Copyright: © Mbah N (2024).

**Abstract**

**Background:** Adult intussusception is rare, in sharp contrast to childhood intussusception. It's often considered a distinct disease entity from the paediatric intussusception because of dissimilarities in the aetiology, clinical presentation and management options. Operative treatment is mandatory for the management of colonic intussusception in the adult patient as many cases are associated with bowel tumours.

**Case presentation:** An 86-year-old male retired civil servant presented with clinical and radiological features of ileocolonic intussusception. He had extended right hemicolectomy. The histology revealed an idiopathic ileocolic intussusception without an associated bowel tumour. He made an uneventful recovery and was discharged on the 8th day after surgery.

**Conclusion:** Adult intussusception is not only rarer than the childhood disease, but requires mandatory surgical operation for treatment. This case involving an elderly patient in his 9th decade of life is reported to highlight the deviation from the usual pattern of presentation of this disease in an adult patient.

**Keywords:** Adult intussusception; Idiopathic; 9<sup>th</sup> decade of life; Ileocolonic; Surgical operation.

**Introduction**

Intussusception, the invagination of a part of the bowel into the adjacent segment, affects both children and adults [1]. However, the aetiology, clinical features and management of adult intussusception are quite different from the paediatric disease [2]. Intussusception represents only about 1% of bowel obstruction in the adult population, 0.08% of all abdominal operations and <0.1% of overall hospital admissions among adults [3].

Unlike childhood intussusception, the adult condition rarely presents with the classical triad of colicky abdominal pain, abdominal lump and the passage of red currant jelly stool [4]. Indeed, the clinical presentation of intussusception in adults is

often ambiguous, elusive and nonspecific, thereby making the diagnosis very challenging [5]. This is because adult intussusception is an infrequent cause of abdominal pain and intestinal obstruction. Likewise, the clinical examination of these patients is often negative. However, meticulous clinical history and physical examination combined with ancillary imaging investigations, like abdominal ultrasound scan and Multi-Detector Computed Tomography (MDCT) scan, readily provide the accurate diagnosis in the adult patient [6].

Whereas the uncomplicated childhood intussusception could be safely managed non-operatively, colonic intussusception in adults require mandatory operative treatment because many cases are associated with malignant bowel tumors [7,8].

**Citation:** Mbah N. Idiopathic Ileocolonic Intussusception in the Elderly: Case Report and Literature Review. *J Clin Med Surgery*. 2024; 4(1): 1149.

### Case presentation

Mr G.I.E, 86-years-old retired civil servant, presented via the Accident and Emergency department of the hospital on referral from a peripheral hospital in September 2023 with 5-days history of post-prandial central abdominal discomfort, abdominal distension, poor appetite, inability to open his bowels properly and occasional haematochezia. He had a single episode of vomiting at the onset and admitted to have lost some weight. He was a known hypertensive and was regular with his medications. His past surgical history was unremarkable.

Clinically, he appeared frail and dehydrated. His vital signs were unremarkable. The abdomen was distended, globally soft and slightly tender, but not peritonitic. There was a palpable mobile mass, the size of an avocado pear, situated at the right upper abdominal region and partly extended into the right lower quadrant.

He came with an abdominal ultrasound scan report which confirmed intussusception.

The abdominopelvic CT scan showed "the small bowel telescoping through the transverse colon up to the splenic flexure. The intussusceptum measured 16.9 cm while the intussusciens measured 18.5 cm. There was associated dilated central bowel loops with air-fluid levels". The radiological conclusion was colo-colonic intussusception involving the transverse colon.

From all the foregoing, our clinical diagnosis was incomplete large bowel obstruction secondary to colonic intussusception.

His PCV was 28%, the serum potassium was 2.8 mmol/L but the viral markers were negative for HIV and hepatitis B and C.

He was duly worked up for an exploratory laparotomy. The patient received 1-unit of blood transfusion and correction of hypokalaemia. He had urethral catheterization, bowel preparation and was commenced on total parenteral nutrition.

Intra-operatively, we found the invagination of the terminal ileum, proximal part of the vermiform appendix and caecum into the ascending and transverse colon. The intussusceptum extended up to the splenic flexure (Figures 1-3). The right iliac fossa was empty and there was 300 mls of serosanguinous fluid

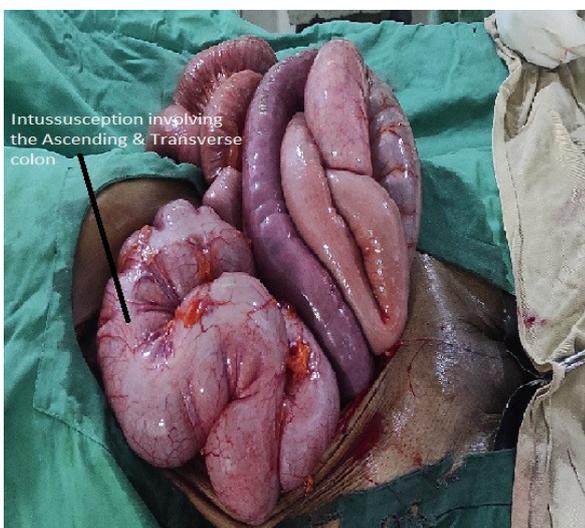

**Figure 1:** Intussusception in situ.

in the peritoneal cavity.

An extended right hemicolectomy was performed with primary ileo-colonic anastomosis. Anal dilation was done at the conclusion of the operation.

The histology report revealed haemorrhagic necrosis with marked mucosal fragmentation and vascular congestion in the ileal section of the intussusceptum and colonic parts of the intussusciens. No malignancy was identified.

The patient made an uneventful post-operative recovery and was discharged home on the 8<sup>th</sup> day after surgery. He's been followed up at the outpatient surgery clinic for 6-months and has remained clinically well.

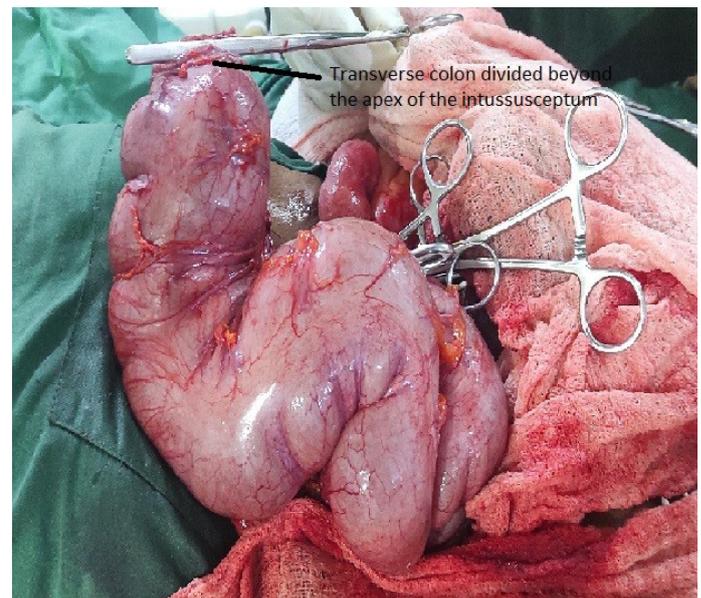

**Figure 2:** Transverse colon divided distal to the apex of the intussusceptum.

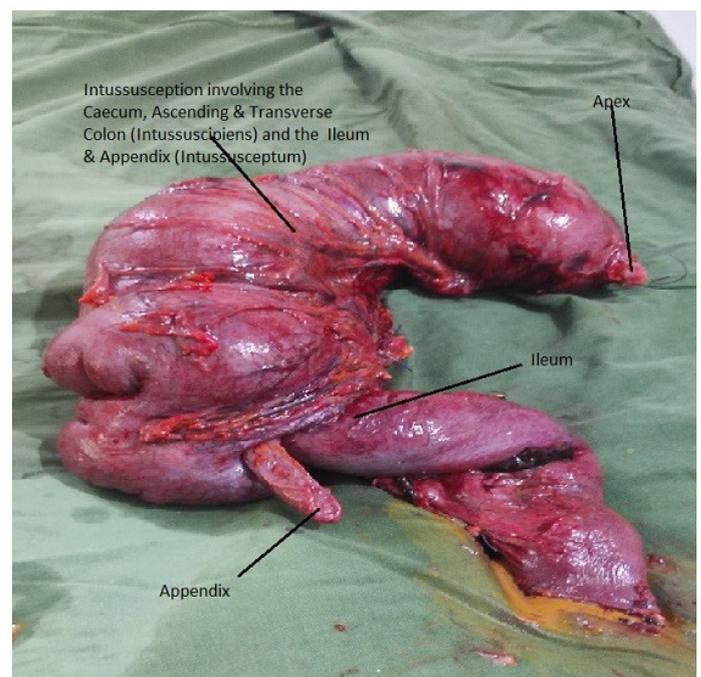

**Figure 3:** Right hemicolectomy specimen comprising the complete intussusception.

## Discussion

Our patient presented in the 9<sup>th</sup> decade of life, an uncommon age for the development of intussusception. About 95% of cases of this disease are seen in children below 16 years, with the majority presenting during infancy [1].

The triad of colicky abdominal pain, presence of a palpable abdominal lump and the passage of red currant jelly stool in a child is pathognomonic of intussusception. This classical triad is only present in about 2% of adults with the disease [9]. The patient presented in this report had a palpable lump and abdominal discomfort, but red currant jelly stool was absent. Rather, the history of occasional haematochezia was obtained. These clinical features mimicked the manifestation of intussusception in children and therefore simplified the diagnosis of this disease in our patient.

Where imaging investigations like abdominal ultrasound scan and CT scan are available, the definitive diagnosis of adult intussusception is straight forward, as in the case presented [6].

The definitive management of adult intussusception requires mandatory surgical treatment because the majority is due to a primary pathology, which may be bowel tumour [7]. When the colon is involved in adult intussusception, malignancy must be excluded [8]. Laparoscopic surgery where available, rather than the open surgical approach, provides a minimally invasive and preferred option for the management of intussusception particularly in the elderly adult patient [10]. Less blood loss, lower morbidity and shorter time to recovery are some of the benefits of the laparoscopic procedure. Our patient received the open surgical operation because laparoscopic surgery was not available at our centre at the time of treatment.

Idiopathic intussusception, where no primary lesion is macroscopically and histologically identified as being the cause and lead point of the disease, occurs mostly in children [2]. Curiously, our patient presented with this form of the disease in his 9<sup>th</sup> decade of life. The colonic site of involvement necessitated resection of the intussusception by an extended right hemicolectomy in the case presented.

## Conclusion

In conclusion, adult intussusception can present with clinical features which are similar to those of the paediatric condition, even in the 9<sup>th</sup> decade of life. The definitive diagnosis in such cases is often straight forward, both clinically and radiologically. However, surgical treatment is mandatory in adult colonic intussusception in order to exclude a possible neoplastic cause and to treat any associated intestinal obstruction.

## Declarations

**Conflict of interest:** None.

**Funding:** None.

**Ethical approval:** This case report is exempt from ethical approval in our institution.

## References

1. Russel RCG, Williams NS, Bulstrode CJK (Editors). Acute intussusception. In: Bailey and Love's short practice of surgery. 23rd Edition. Arnold; London. 2000: 1067-69.
2. Mbah N. Adult intussusception: Current perspective. *Orient Journal of Surgical Sciences*. 2021; 2: 1-13.
3. Zubaidi A, Al-Saif F, Silverman R. Adult intussusception: A retrospective review. *Dis. Colon Rectum*. 2006; 49: 1546-51.
4. Ugwu BT, Mbah N, Yiltok SJ, et al. Adult Intussusception: The Jos Experience. *West African Journal of Medicine*. 2001; 20: 213-216.
5. Gordon RS, O'Dell KB, Namon AJ et al. Intussusception in adults—a rare disease. *J Emerg Med*. 1991; 9: 337-42.
6. Valentini V, Buquicchio GL, Galluzzo M, et al. Intussusception in adults: The role of MDCT in the identification of the site and cause of obstruction. *Gastroenterology Research and Practice*. 2016; 5623718. <http://dx.doi.org/10.1155/2016/5623718>
7. Su T, He L, Zhou T, et al. Most adult intussusception are caused by tumours: A single-centre analysis. *Cancer Management and Research*. 2020; 12: 10011-15.
8. Sanders GB, Hagan WH, Kinnaird DW. Adult intussusception and carcinoma of the colon. *Ann Surg*. 1958; 147: 796- 804.
9. Onkendi EO, Grotz TE, Murray JA, et al. Adult intussusception in the last 25 years of modern imaging: Is surgery still indicated? *J Gastrointest Surg*. 2011; 15: 1699-1705.
10. Kang S, Lee SI, Min BW, et al. A multicenter comparative study between laparoscopic and open surgery for intussusception in adults. *Colorectal Dis*. 2020.